

Orthopedic Foundation for Animals Preliminary (Consultation) Report

ARCH VIEW PEARL
registered name

LABRADOODLE
breed

0A01624309
tattoo/microchip/DNA profile

1520516
application number

01432061
film/case no(s)

ALAA026268
registration number

F
sex

12/7/2011
date of birth

9
age at evaluation in months

10/16/2012
date of report



A Not-For-Profit
Organization

Owner DARAH GESTES
470 BARKWOOD LN
GLEN CARBON, IL 62034

Veterinarian VETERINARY GROUP OF CHESTERFIELD
17709 EDISON AVE STE A
CHESTERFIELD, MO 63005-1218

Evaluations of Animals less than 12 months of age can be performed for private use of the owner.
However, certification will not be possible at this age.

OFA recommends that the test be repeated when the animal reaches 12 months of age.

Test: THYROID

Results: NORMAL

Sincerely,

G.G. KELLER, DVM, MS, DACVR
CHIEF OF VETERINARY SERVICES



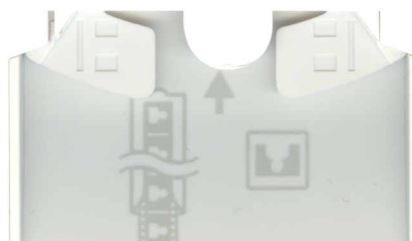

Orthopedic Foundation for Animals Preliminary (Consultation) Report



A Not-For-Profit
Organization

ARCH VIEW PEARL
registered name

LABRADOODLE
breed

0A01624309
tattoo/microchip/DNA profile

1520516
application number

ALAA026268
registration number

F
sex

12/7/2011
date of birth

4
age at evaluation in months

5/10/2012
date of report

film/case no(s)

Owner

DARAH GESTES
470 BARKWOOD LN
GLEN CARBON, IL 62034

Veterinarian

VETERINARY GROUP OF CHESTERFIELD
17709 EDISON AVE STE A
CHESTERFIELD, MO 63005-1218

RADIOGRAPHIC EVALUATION OF PELVIC PHENOTYPE WITH RESPECT TO HIP DYSPLASIA

* The study must be repeated when the animal is 24 months of age or older to qualify for an OFA number.

- | | |
|---|---|
| <p><input checked="checked" type="checkbox"/> EXCELLENT HIP JOINT CONFORMATION*
superior hip joint conformation as compared with other individuals of the same breed and age</p> <p><input type="checkbox"/> GOOD HIP JOINT CONFORMATION*
well formed hip joint conformation as compared with other individuals of the same breed and age</p> <p><input type="checkbox"/> FAIR HIP JOINT CONFORMATION*
minor irregularities of the hip joint conformation as compared with other individuals of the same breed and age</p> | <p><input type="checkbox"/> BORDERLINE HIP JOINT CONFORMATION
marginal hip joint conformation of indeterminate status with respect to hip dysplasia at this time – Repeat study in six months</p> <p><input type="checkbox"/> MILD HIP DYSPLASIA
radiographic evidence of minor dysplastic changes of the hip joints</p> <p><input type="checkbox"/> MODERATE HIP DYSPLASIA
well defined radiographic evidence of dysplastic changes of the hip joints</p> <p><input type="checkbox"/> SEVERE HIP DYSPLASIA
radiographic evidence of marked dysplastic changes of the hip joints</p> |
|---|---|

RADIOGRAPHIC FINDINGS

HIP JOINTS - STANDARD VD VIEW

- subluxation
- remodeling of femoral head/neck
- osteoarthritis/degenerative joint disease
- shallow acetabula
- acetabular rim/edge change
- unilateral pathology left right
- transitional vertebra
- spondylosis
- panosteitis
- other

ELBOW JOINTS - FLEXED LATERAL VIEW

negative for elbow dysplasia L R

ELBOW DYSPLASIA

Grade I	L <input type="checkbox"/>	R <input type="checkbox"/>
Grade II	L <input type="checkbox"/>	R <input type="checkbox"/>
Grade III	L <input type="checkbox"/>	R <input type="checkbox"/>

RADIOGRAPHIC FINDINGS

degenerative joint disease (DJD)	L <input type="checkbox"/>	R <input type="checkbox"/>
united anconeal process (UAP)	L <input type="checkbox"/>	R <input type="checkbox"/>
fragmented coronoid process (FCP)	L <input type="checkbox"/>	R <input type="checkbox"/>
osteochondrosis	L <input type="checkbox"/>	R <input type="checkbox"/>

Consultation by:

G.G. Keller DVM

G.G. KELLER, DVM, MS, DACVR
CHIEF OF VETERINARY SERVICES

